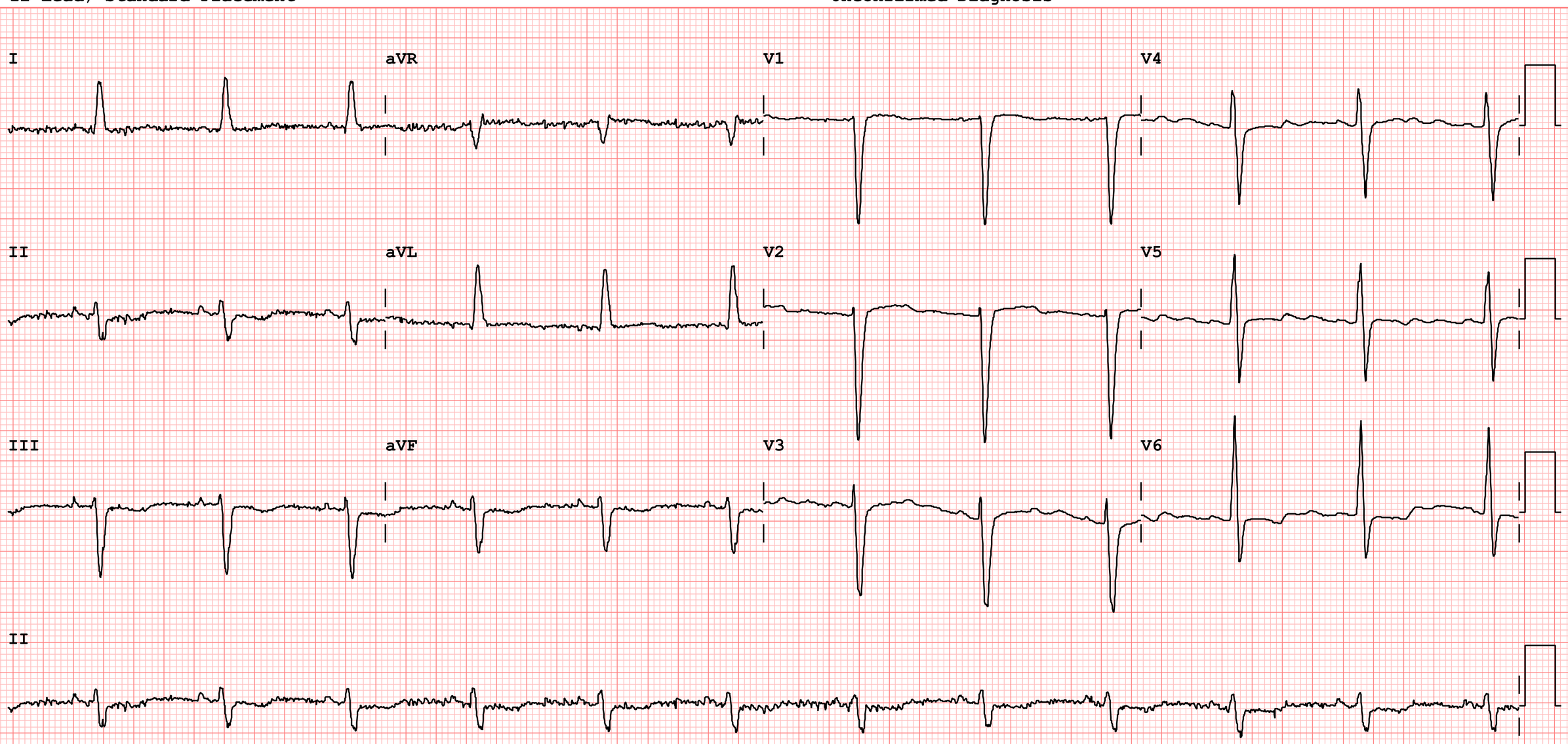
BOSHETTY LAXMI 16/09/2020 10:56:06

55 Years Female SRINIVASA HEART CENTRE,HNK,WGL.

Rate	72	. SINUS RHYTHM	normal P axis, V-rate 50- 99
RR	833	. INCOMPLETE LEFT BUNDLE BRANCH BLOCK	QRSd>110mS, terminal axis(-90,-1)
PR	136	. LEFT VENTRICULAR HYPERTROPHY	multiple voltage criteria
QRSD	120		
QT	427		
QTcB	468		
QTcF	454		
--AXIS--			
P	64		
QRS	-43		
T	267		

- ABNORMAL ECG -

12 Lead; Standard Placement Unconfirmed Diagnosis



Device: Speed: 25 mm/sec Limb: 10 mm/mV Chest: 10.0 mm/mV F 60~ 0.15-150 Hz 100B CL P?